



Outbreak of mortality associated with Acipenser Iridovirus European (AcIV-E) detection in Siberian Sturgeon (*Acipenser baerii*) farmed in Sweden

Axén, Charlotte; Vendramin, Niccolò; Toffan, Anna

Published in:
Fishes

Link to article, DOI:
[10.3390/fishes3040042](https://doi.org/10.3390/fishes3040042)

Publication date:
2018

Document Version
Publisher's PDF, also known as Version of record

[Link back to DTU Orbit](#)

Citation (APA):
Axén, C., Vendramin, N., & Toffan, A. (2018). Outbreak of mortality associated with Acipenser Iridovirus European (AcIV-E) detection in Siberian Sturgeon (*Acipenser baerii*) farmed in Sweden. *Fishes*, 3(4), [42]. <https://doi.org/10.3390/fishes3040042>

General rights

Copyright and moral rights for the publications made accessible in the public portal are retained by the authors and/or other copyright owners and it is a condition of accessing publications that users recognise and abide by the legal requirements associated with these rights.

- Users may download and print one copy of any publication from the public portal for the purpose of private study or research.
- You may not further distribute the material or use it for any profit-making activity or commercial gain
- You may freely distribute the URL identifying the publication in the public portal

If you believe that this document breaches copyright please contact us providing details, and we will remove access to the work immediately and investigate your claim.

Case Report

Outbreak of Mortality Associated with *Acipenser Iridovirus European* (AcIV-E) Detection in Siberian Sturgeon (*Acipenser baerii*) Farmed in Sweden

Charlotte Axén ^{1,*}, Niccolò Vendramin ² and Anna Toffan ³ ¹ Swedish National Veterinary Institute (SVA), 751 89 Uppsala, Sweden² National Institute of Aquatic Resources, Technical University of Denmark, 2800 Kgs. Lyngby, Denmark; niven@aqua.dtu.dk³ Istituto Zooprofilattico Sperimentale delle Venezie, 35020 Legnaro, Italy; atoffan@izsvenezie.it

* Correspondence: charlotte.axen@sva.se; Tel.: +46-18-674376

Received: 5 September 2018; Accepted: 5 October 2018; Published: 16 October 2018



Abstract: Infectious disease is a major challenge in aquaculture and poses a constraint for the development of farming of new species. In 2017, Siberian sturgeon (*Acipenser baerii*) juveniles were imported from Italy to a Swedish farm. Transport conditions were suboptimal. Thirty percent died during transport and within the first days after arrival. Ten days after arrival, mortalities started to occur again, which prompted initiation of an investigation into the mortalities. Diseased fish were transported live to the National Veterinary Institute (SVA) for necropsy and further analysis. Pathological and histopathological investigation was conducted. Virology was performed on gills and internal organs by cell culture isolation and using specific PCR protocols against nervous necrosis virus (NNV) and *Acipenser iridovirus European* (AcIV-E). The juveniles displayed neurological signs such as lethargy, inability to maintain an upright position, and erratic swimming. Body condition was below normal, and gills were pale. One fish had petechial hemorrhages on the abdomen and the snout. Two specimens had intestinal hyperemia. Ventricles were air-filled, and swim bladders were deflated. Viral cell cultures gave negative results, but PCR analysis of gills and internal organs detected the presence of AcIV-E. We conclude that AcIV-E was associated with disease and high mortality in the sturgeon juveniles, and stress probably aggravated the course of the infection.

Keywords: siberian sturgeon; central nervous system signs; *Acipenser iridovirus European*; viral nervous necrosis; *Acipenser herpesvirus*; gas bubble disease; polymerase chain reaction

1. Introduction

Sturgeon farming increased in the last decade due to the demand for caviar and sturgeon meat [1,2]. Sturgeons adapted well to farming conditions, but due to limited knowledge about epidemiology and disease control methods, infectious disease is a major challenge in sturgeon aquaculture [1]. In addition, none of the primary viral infections (nervous necrosis virus (NNV), *Acipenser iridoviruses*, *Acipenser herpesviruses*, and *Acipenser adenovirus*) that can cause extensive losses in sturgeon farms are regulated in the World Organization for Animal Health (OIE) or European Union (EU) legislations. This means that regular screening for viral disease and restrictions for trade are poorly implemented, contributing to the spread of pathogens through subclinically infected individuals.

In recent years, several mortality events in different sturgeon farms across Europe were investigated [1,3]. The same etiological agent, a new virus, was detected and associated with clinical disease in different sturgeon species (*Acipenser baerii*, *A. gueldenstaedtii*, *A. naccari*, and *Huso huso*).

The virus—*Acipenser iridovirus* European (AcIV-E)—appeared to be closely related to North American sturgeon iridoviruses, in particular with the white sturgeon iridovirus (WSIV) and the Nema virus (NV). The taxonomical classification of these viruses is yet to be elucidated. They were recently moved from *Iridoviridae* to *Mimiviridae* [4,5], a viral family characterized by extreme genomic complexity and plasticity. In fact, the genomes of these viruses are still largely unknown. Additionally, much other important information, e.g., pathogenesis, transmission routes, and epidemiology of these viruses, is lacking, making virus and disease control extremely difficult. Unfortunately, all virus isolation attempts failed, hindering the comprehension of many of these aspects.

In the summer of 2017, a newly built recirculating aquaculture system (RAS) farm in Sweden received a batch of 2000 Siberian sturgeon (*Acipenser baerii*) juveniles from an Italian farm. Due to disease and mortalities that occurred, a diagnostic investigation was performed.

2. Results

2.1. Case History

The Swedish farm ordered 7 g juveniles; however, on arrival, the average weight was 3.5 g. The age of the juveniles was not stated; however, according to a growth curve, it takes approximately 45 days for Siberian sturgeon juveniles to reach 3.5–4 g (Swedish farmer, personal communication). These were the first fish introduced to the farm; thus, no disease could have been present at the site prior to this import. The juveniles were transported in aerated plastic bags inside a box. The box was not sent with live animal markings, and it is unclear whether it was placed in a pressurized cabin or not during the flight. In addition, customs clearance in Sweden was delayed for several hours because the package was not sent to the animal border control station. By the time the fish reached the farm, they were in transit for 12–14 h. All juveniles were put together in a 20 m³ tank, producing a fish density of 350 g/m³. Water temperature was approximately 20 °C. Additional tanks without fish were run in parallel to start up the facility. The water was mainly recirculated; however, approximately 15 m³ of municipal water that settled in sedimentation tanks for 36–48 h before being transferred to the fish tanks was added each day. Water quality (oxygen, carbon dioxide, nitrate, nitrite, ammonium, pH, and sodium chloride) was continuously monitored. During transport and in the next few days, 30% of the juveniles died. The remaining 70% of the batch seemed to settle properly; however, about 10 days after arrival, the juveniles started displaying buoyancy problems, lethargy, and anorexia, and mortalities started to occur again. The day before that, the farmer altered the water inlet by mixing well water into the municipal water. No surge in dissolved nitrogen, oxygen, or other water parameters were recorded; however, the farmer suspected gas bubble disease and returned to a full municipal water supply. Still, disease and mortalities continued. After another week, a diagnostic investigation was started to look deeper into the problem and rule out infectious disease.

2.2. Clinical Observation and Necropsy

In the first batch of fish sent for diagnosis (July 2017, $n = 6$), all specimens displayed varying degrees of central nervous system (CNS) signs with erratic swimming, buoyancy and equilibrium problems, or complete lethargy (Supplementary Material, Video S1). Most fish hyperventilated, and all fish had below-average body condition (Figure 1a). At necropsy, eyes were clear and there was no sign of exophthalmia or presence of gas bubbles in the skin or mouth. No external parasites were identified via direct microscopy of skin and gill scrapings. Gills were pale and abdomens were distended. One fish had petechial hemorrhages in the skin at the pelvic fins and the anus (Figure 1b). The abdominal distension was caused by air-filled ventricles (Figure 1c). Little or no feed residues were present in the gastrointestinal system. Swim bladders were completely deflated in all fish (Figure 1d). The intestine was hyperemic in two fish (Figure 1d). Spleens could not be identified. Kidneys were thin and pale.

Figure 1. Symptoms at necropsy of the first six sturgeon juveniles sent in July. (a) Poor body condition. (b) Petechial hemorrhages in the pelvic fin area. (c) Severe distension of the ventricle. (d) A deflated swim bladder (white arrow), a ventricle not distended by air (black arrow), and a fluid-filled, hyperemic intestine.

The second batch of fish (August 2017, $n = 10$) was sent in two different boxes marked as “healthy” ($n = 5$) and “diseased” ($n = 5$). The farmer selected and separated the fish into these two groups for transport based on their behavior in the fish tank. The five “diseased” and one of the “healthy” juveniles displayed the same CNS signs as described above and the fish were thin. Gills were slightly to moderately pale. In a few fish, pupils were dilated, and the skin was darker than normal. Hematocrit was measured and appeared lower in the diseased group (21–30%, $n = 3$) compared to the “healthy” group, (29%, $n = 1$; 45–53%, $n = 4$), but determined as non-significant using Fisher’s exact test. For two juveniles in the diseased group, hemolysis made interpretation of hematocrit impossible.

2.3. Histology and Cytology

Severe epithelial hypertrophy and mild lymphocytic infiltration was seen in the gill epithelium; however, typical iridoviral inclusions were not seen (Figure 2a). Necrotic lesions or presence of vacuoles indicative of viral nervous necrosis (VNN) could not be seen in the brain. One potential iridovirus inclusion was seen in the lip of one fish (Figure 2b). Gas bubbles could not be detected in any of the investigated tissues. Blood smears showed regenerative anemia, with a high number of degenerated erythrocytes, erythroblasts, and proerythrocytes (Figure 3). Anemia and regeneration were more prominent in July than in August.

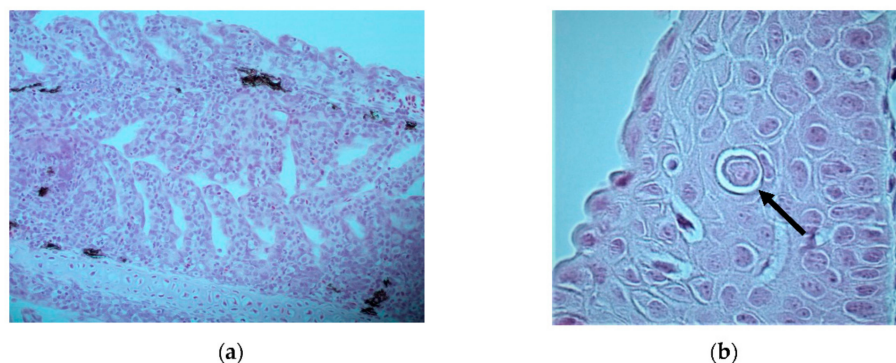

Figure 2. (a) Secondary gill lamellae (20 \times) with severe epithelial hypertrophy. (b) Close-up of lip epithelium (40 \times) with a potential iridovirus-infected cell (black arrow).

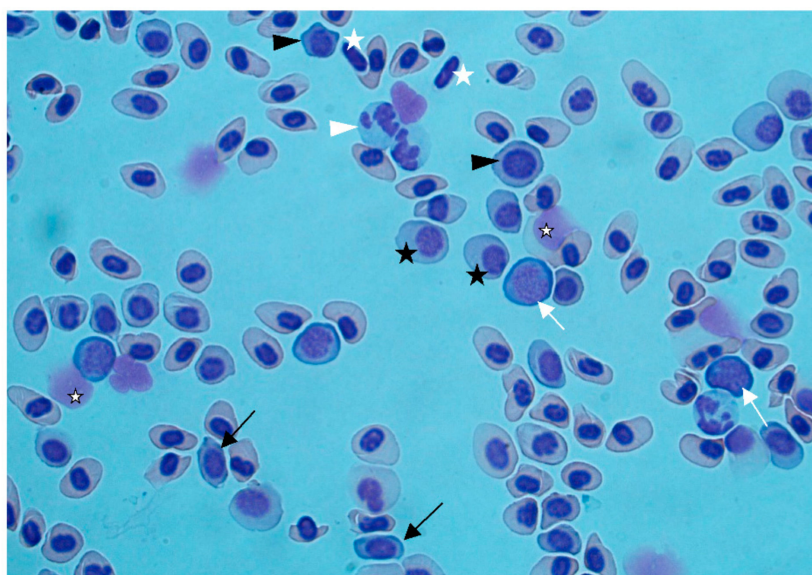

Figure 3. Blood smear (100×) from one of the juveniles sampled in July. Mature erythrocytes are deformed, sometimes with fragmented nuclei. Erythroblasts (black arrowhead), proerythrocytes (black arrow), swelling erythrocytes (black star), and a few smudge cells (white star, black outline) are present. Thrombocytes (white star), neutrophils (white arrowhead), and monocytes (white arrow) are also present in the photo.

2.4. Virology and Bacteriology

All samples used to inoculate cell cultures produced negative results despite the multiplicity of cell lines and temperatures tested (Table 1). Two subsamples (sample 1-1, 1-2) of internal organ pools (including brain) from three fish in July were negative for NNV but gave faint signals for AcIV-E in quantitative real-time polymerase chain reaction (qRT-PCR). From one of the samples, an amplicon could be obtained using conventional PCR. The amplicon was sequenced, confirming presence of AcIV-E (Table 2, sample 1-1). Subsequent qRT-PCR of gill tissue, considered to be the target tissue for AcIV-E detection [2], collected in August provided further evidence for the presence of AcIV-E DNA (Table 2, samples 2-1–2-5, 2-7, 2-9). Conventional PCR confirmed the qRT-PCR results and a partial sequence of the major capsid protein (*MCP*) gene (1303 bp) was obtained. Sequence analysis revealed a nucleotide similarity of 99% with previously published sequences of AcIV-E. The new sequence was submitted to GenBank under the accession number MH817858.

No bacterial growth except for sparse mixed flora in the ventricle of one fish was detected.

Table 1. Cell lines and temperatures used for viral cultivation of organ pools from Siberian sturgeon juveniles.

Cell Line	Temperature (°C)
Bluegill fry (BF-2)	15
Common carp brain (CCB)	20
Epithelioma Papulosum Cyprini (EPC)	15
Grunt fin (GF)	20
Snakehead (SSN-1)	25
SSN clone (E11)	20
White sturgeon skin (WSSK)	15 + 20

Table 2. Results from qRT-PCR, conventional PCR, and sequencing of the major capsid protein (MCP) gene of *Acipenser iridovirus* European (AcIV-E) in nine sturgeon samples. In Batch 1, two subsamples from one organ pool were assayed. In Batch 2, all five diseased fish and two healthy fish (as identified by the farmer) were sampled and assayed.

Sample (Batch-Fish) ¹	Status of Individual	Organ	qPCR (CT) ²	Conventional PCR	Sequencing
1-1	Diseased	Internal (pool)	Doubt (37.57)	Pos	AcIV-E
1-2	Diseased	Internal (pool)	Doubt (38.06)	Neg	ND
2-1	Diseased	Gills	Neg (no CT)	Neg	ND
2-2	Diseased	Gills	Doubt (38.38)	Neg	ND
2-3	Diseased	Gills	Pos (29.78)	Pos	AcIV-E
2-4	Diseased	Gills	Neg (no CT)	Neg	ND
2-5	Diseased	Gills	Doubt (37.48)	Neg	ND
2-7	“Healthy” ³ with clinical signs	Gills	Pos (32.47)	Pos	AcIV-E
2-9	“Healthy” ³	Gills	Neg	Neg	ND

¹ Samples 1-1 and 1-2 are subsets of the same organ pool from fish 1, 2 and 3 in Batch 1. From Batch 2 sample 2-6, 2-8 and 2-10 (healthy individuals) were not used for PCR analysis. ² Threshold value (CT) for positive samples = 37.00 cycles; Doubtful = 37.00–39.00 cycles; Negative >39.00 cycles; ND = not done. ³ Healthy as judged by the farmer, based on behavior in the fish tank when selected for submission to the Swedish National Veterinary Institute (SVA). Fish 2-7 displayed clinical signs of disease after submission.

3. Discussion

The only pathogenic agent found in the diseased sturgeon was AcIV-E. AcIV-E was described in both Siberian and Russian sturgeon [1,3]. In an Italian farm rearing both species, higher mortality due to AcIV-E was present in Russian sturgeon compared to Siberian sturgeon—90% vs. 50% [1]—suggesting a lower susceptibility to the virus in Siberian sturgeon [1,3]. In the case described here, a cumulative mortality of 95% (including the initial 30% mortality around transport) was reached two months from arrival in the imported batch of juvenile Siberian sturgeon.

Despite inoculation on several cell lines, no virus growth was seen. So far, only white sturgeon iridovirus was successfully isolated upon cell culture [6], whereas AcIV-E is yet to be isolated [3]. Thus, our negative cell culture results did not exclude iridovirus infection, but rather, helped exclude other viruses such as NNV and infectious pancreatic necrosis virus (IPNV), which multiply on some of the cell lines used.

Sturgeon iridoviruses infect epithelial cells in gills, oropharynx, nasal organs, and the epidermis [7], and are known to cause a chronic wasting syndrome [6]. However, infection was also associated with neurological signs [1,2]. The farmer’s suspicion of gas bubble disease was not considered a probable diagnosis after observation of live juveniles and necropsy, since the neurological signs and necropsy findings together strongly indicated the presence of a viral infection based on previous observations [1,2,6]. Clinical signs agreed with what was described for AcIV-E in Russian sturgeon [2]; however, infection with NNV was also a possibility. Histopathology was not indicative of NNV infection. Gill epithelial hypertrophy could indicate iridoviral infection; however, only one potential iridoviral inclusion body was found in the lip epithelium. This specific fish was not tested by PCR, and thus, infection was not confirmed. However, molecular biology analyses confirmed the presence of AcIV-E and absence of NNV in samples from other fish. Low prevalence of typical iridoviral histological lesions in AcIV-E-infected Siberian sturgeon was previously described [3]; thus, the histopathology in this case is in line with previous findings.

Regenerative anemia can be an effect of viral infection. Consistent with the epitheliotropic nature of sturgeon iridoviruses, it should not be present, and it was not described in any of the available references regarding AcIV-E. However, anemia is common in infections with systemic iridoviruses such as red sea bream iridovirus (RSIV) and infectious spleen and kidney necrosis virus (ISKNV) [8] in fish. Further investigations of new cases are needed to determine if this is a clinical sign caused by AcIV-E. The observed hyperventilation was probably due to both the anemia and the

infection/hypertrophy of the gill epithelium, as both cause a decreased ability to extract oxygen from the water, which induces hypoxia. Why the fish swallowed so much air that their ventricles were distended is unclear. Air-filled ventricles and intestines were also observed in other AcIV-E outbreaks (A. Toffan, personal communication).

There were no indications of concurrent bacterial disease affecting the fish; however, poor transport conditions probably contributed to the high mortality by inducing severe stress, predisposing infected individuals to developing disease, and increasing infection susceptibility in uninfected individuals [9], thus triggering the onset of clinical disease from a latent infection.

Infectious disease is a major bottleneck for the development of aquaculture activities, and viral diseases in particular represent a challenge due to the lack of treatment. Disease control in sturgeon farming is difficult because of the lack of knowledge about disease epidemiology and control methods [1]. Thus, there is poor implementation of preventive and control measures for viral diseases of sturgeon. Further problems arise because none of the sturgeon viruses are controlled through legislation. EU member state (MS) authorities only take EU-regulated diseases and those diseases that the MS accept have additional guarantees taken into account upon import. For Sweden, which is classified as free from all EU-listed fish diseases and has no other serious viral diseases that are detected regularly, this poses a major threat to fish health. This case is one example of what can happen when potentially serious infections are overlooked when fish are transferred from one farm to another, whether crossing a border or not. For aquaculture in general, not only for Sweden, an overview of diseases, and in particular the viral ones, in other species than salmonid fish is necessary. For example, the provision of species- or fish-group-specific recommendations for health certificates at the time of sale both regionally and internationally could be suggested to prevent the spread of diseases with large economic losses for the purchasing farms, as well to prevent introduction of serious disease to new regions. This would also provide a knowledge base and leverage for MS authorities to apply for additional guarantees regarding specific diseases threatening important aquaculture species in their countries.

4. Materials and Methods

Juveniles were sent live in two batches to the Swedish National Veterinary Institute (SVA) for necropsy and further analysis. The first batch, sent in July, contained six diseased juveniles. The second batch, sent in August, contained ten fish, of which five were considered as healthy by the farmer. Euthanization was performed using an overdose of buffered tricaine (MS-222). Five milliliters of 25 mg/mL MS-222 solution and 4.5 mL of 20 mg/L NaHCO₃ buffer were added to a bucket containing 1 L of water and sturgeon juveniles. For the second batch, two buckets were used to keep the two groups separate. Fish were immediately necropsied, and tissues were sampled from fish with apparent clinical signs, and, from the second batch, also from two fish without symptoms (of which samples from one fish were used) for various analyses as described below.

Hematocrit was measured in the second batch of fish. Blood smears were made by cutting the tail and one drop of blood was put on a glass slide and spread out using another slide. Dried blood smears were stained with May Grünwald Giemsa using a modified protocol from Pappenheim [10]. Selected tissues (brain, kidney, liver, gills, spleen, and ventricle) and two whole juveniles were preserved for histology in 4% buffered formaldehyde for five days. Tissues were then embedded in paraffin and prepared for microscopy using standard procedures. Sections were stained with hematoxylin and eosin (H&E). Sections were visualized at 2–100× using light microscopy.

Fish other than salmonids are still rare in Swedish aquaculture, and viral diagnostics for non-salmonid viruses, except spring viremia of carp (SVC) and koi herpesvirus (KHV), are not present at the SVA. From the first batch, internal organs (kidney, heart, spleen, and brain) from three fish were, thus, put in Eagle's minimum essential medium (EMEM), prepared for cell culture inoculation, frozen at −70 °C as two subsamples, and sent on dry ice to the EU reference laboratory for fish in Kongens Lyngby, Denmark for viral cultivation and to Istituto Zooprofilattico Sperimentale delle Venezie

(IZSve), Italy for PCR and subsequent sequencing. From the second batch of fish, individual organs (kidney, heart, spleen, brain, and gills) were also put in PCR tubes and frozen at -70°C . Individual gill samples from all five diseased (samples 2-1–2-5) and two “healthy” (samples 2-7, 2-9) (of which one had clinical signs of disease) were sent on dry ice to IZSve for PCR and subsequent sequencing. Fish 6 (sample 2-6), 8 (sample 2-8) and 10 (sample 2-10) from the last batch were not used for PCR analysis. Viral cultivation was performed on pooled samples of spleen, kidney, heart, and brain. Samples were ground with sterile sand quartz in sterile cooled mortars, diluted 1:10 in EMEM supplemented with 10% fetal bovine serum, 2% antibiotic/antimycotic solution containing 10,000 IU/mL penicillin G, 10 mg/mL streptomycin sulfate, 25 $\mu\text{g}/\text{mL}$ amphotericin B, 0.4% 50 mg/mL kanamycin solution, and centrifuged at $4000\times g$ at 4°C for 15 min. Supernatants were collected and kept at 4°C overnight to give the antibiotics time to inhibit bacterial growth. Thereafter, supernatants were inoculated at final dilutions of 1:100 and 1:1000 onto several cell lines and incubated at different temperatures (see Table 1, Section 2.4 for details). Cultivation was done for seven days, followed by a passage to fresh cells and sub cultivation for another seven days before final observation for cytopathological effects.

RNA was extracted using NucleoSpin[®] RNA (Macherey-Nagel) according to the manufacturer’s instruction. The qRT-PCR for nervous necrosis virus (NNV) was performed according to the protocol developed by Baud et al. [11].

DNA was extracted using the High Pure PCR Template Preparation Kit (Roche, Mannheim, Germany) according to the manufacturer’s instruction, and qRT-PCR for AcIV-E was performed as previously described [3]. Briefly, targeting the AcIV-E major capsid protein (*MCP*) gene, the qRT-PCR reaction was performed in 25 μL with 400 nM of each primer (oPVP346 and oPVP347) and a 150-nM probe tqPVP20 (Multiplex PCR kit; Qiagen, Hilden, Germany). Reactions were performed on a CFX 96 apparatus (Bio-Rad, Hercules, CA, USA). The following protocol was adopted: initial denaturation for 15 min at 95°C , 40 cycles of denaturation for 15 s at 94°C and annealing for 60 s at 60°C . A positive control (plasmid kindly provided by Dr. Laurent Bigarré, ANSES, France), as well as negative controls, was used in each run.

Confirmatory conventional PCR was performed on samples positive in qRT-PCR. Primers oPVP339–oPVP344 targeting a large segment of the *MCP* gene was used. Briefly, PCR was performed in 25 μL with 800 nM of each primer, 1.5 mM MgCl_2 , 200 μM deoxyribonucleotide triphosphate (dNTP), and 1.25 U Platinum Taq (Platinum Taq DNA polymerase kit; Invitrogen, Carlsbad, CA, USA). The following cycles were applied: one step of 5 min at 95°C for Taq polymerase activation, followed by 40 cycles at 94°C for 30 s, 53°C for 30 s, 72°C for 60 s, and a final extension at 72°C for 10 min. A volume of 7 μL of end product was run on 7% acrylamide gel at 200 V, 400 mA, 100 W for 40 min.

Sanger sequencing was done according to standard procedures [12]. Sequencing data were assembled using SeqScape v2.5 (Applied Biosystems, Foster City, CA, USA).

Sampling for bacteriology was done from kidney and ventricle in two fish from the first batch. Samples were inoculated on 5% horse blood agar and Tryptone Yeast Extract Salts (TYES) agar and incubated at 20°C for five days.

5. Conclusions

We describe here a severe disease outbreak associated with AcIV-E detection. Stressful transport conditions probably played an important role in exacerbating the mortality. This is another case confirming that iridovirus infections can be associated with severe losses in sturgeon farms. Sturgeon-specific viruses are not controlled by legislation, facilitating the spread of disease with sub-clinically infected individuals, and contributing to the already problematic issue of working with sturgeon health.

Supplementary Materials: The following are available online at <http://www.mdpi.com/2410-3888/3/4/42/s1>: Video S1: Three live Siberian sturgeon juveniles showing different signs of viral infection. Lethargy, loss of equilibrium, erratic swimming, buoyancy problems, hyperventilation and emaciation can be seen.

Author Contributions: C.A. performed observations, necropsies, and histopathology, and wrote the paper. A.T. contributed with knowledge on sturgeon viral infections and performed PCRs and subsequent data analysis. N.V. contributed with knowledge on sturgeon viral infections and performed cell culture analyses. A.T. and N.V. contributed with parts about their laboratory work to the manuscript and suggested changes to other parts.

Funding: This research received no external funding.

Acknowledgments: We thank the farm owners, who paid for all analyses and agreed to the publication of their case.

Conflicts of Interest: The authors declare no conflict of interest.

References

1. Ciulli, S.; Volpe, E.; Sirri, R.; Passalacqua, P.L.; Cesa Bianchi, F.; Serratore, P.; Mandrioli, L. Outbreak of mortality in Russian (*Acipenser gueldenstaedtii*) and Siberian (*Acipenser baerii*) sturgeons associated with sturgeon nucleo-cytoplasmic large DNA virus. *Vet. Microbiol.* **2016**, *191*, 27–34. [[CrossRef](#)] [[PubMed](#)]
2. Prearo, M.; Pedron, C.; Caruso, C.; Pastorino, P.; Masoero, L.; Burioli, E.; Bigarré, L.; Toffan, A. *Acipenser Iridovirus*-European (AcIV-E) in Russian Sturgeon farmed in Italy: cases description. In Proceedings of the 18th International Conference for the European Association of Fish Pathologists, Belfast, Northern Ireland, 4–7 September 2017; Abstract 068-P. p. 286.
3. Bigarré, L.; Lesne, M.; Lautraite, A.; Chesneau, V.; Leroux, A.; Jamin, M.; Boitard, P.M.; Toffan, A.; Prearo, M.; Labrut, S.; et al. Molecular identification of iridoviruses infecting various sturgeon species in Europe. *J. Fish Dis.* **2017**, *40*, 105–118. [[CrossRef](#)] [[PubMed](#)]
4. Clouthier, S.; Breyta, R.; Kurath, G.; Anderson, E. Sturgeon nucleo-cytoplasmic large DNA virus phylogeny. In Proceedings of the 10th International Symposium on Viruses of Lower Vertebrates, Budapest, Hungary, 4–7 June 2017; p. 58.
5. Waltzek, T.B. Overview of the nucleo-cytoplasmic large DNA viruses (NCLDV). In Proceedings of the 10th International Symposium on Viruses of Lower Vertebrates, Budapest, Hungary, 4–7 June 2017; p. 57.
6. Watson, L.R.; Groff, J.M.; Hedrick, R.P. Replication and pathogenesis of white sturgeon iridovirus (WSIV) in experimentally infected white sturgeon *Acipenser transmontanus* juveniles and sturgeon cell lines. *Dis. Aquat. Organ.* **1998**, *32*, 173–184. [[CrossRef](#)] [[PubMed](#)]
7. Whittington, R.J.; Becker, J.A.; Dennis, M.M. Iridovirus infections in finfish—Critical review with emphasis on ranaviruses. *J. Fish Dis.* **2010**, *33*, 95–122. [[CrossRef](#)] [[PubMed](#)]
8. Kurita, J.; Nakajima, K. Megalocytiviruses. *Viruses* **2012**, *4*, 521–538. [[CrossRef](#)] [[PubMed](#)]
9. Branson, E. Environmental aspects of aquaculture. In *Aquaculture for Veterinarians*, 1st ed.; Brown, L., Ed.; Pergamon Press Ltd.: Oxford, UK, 1993; ISBN 0 08 040835 4.
10. Pappenheim, A. Die kombinierte May-Grünwald-Giemsa-Färbungsmethode als histologische Universalübersichtsfärbung. *An. An.* **1912**, *42*, 525–527.
11. Baud, M.; Cabon, J.; Salomoni, A.; Toffan, A.; Panzarin, V.; Bigarré, L. First generic one step real-time Taqman RT-PCR targeting the RNA1 of betanodaviruses. *J. Virol. Methods* **2015**, *211*, 1–7. [[CrossRef](#)] [[PubMed](#)]
12. Abbadi, M.; Zamperin, G.; Gastaldelli, M.; Pascoli, F.; Rosani, U.; Milani, A.; Schivo, A.; Rossetti, E.; Turolla, E.; Gennari, L.; et al. Identification of a newly described OsHV-1 μ var from the North Adriatic Sea (Italy). *Gen. Virol.* **2018**, *99*, 693–703. [[CrossRef](#)] [[PubMed](#)]



© 2018 by the authors. Licensee MDPI, Basel, Switzerland. This article is an open access article distributed under the terms and conditions of the Creative Commons Attribution (CC BY) license (<http://creativecommons.org/licenses/by/4.0/>).