



Toxoplasmosis in a red fox (*Vulpes vulpes*)

a case report

Jensen, Tim Kåre

Publication date:
2014

Document Version
Publisher's PDF, also known as Version of record

[Link back to DTU Orbit](#)

Citation (APA):
Jensen, T. K. (Author). (2014). Toxoplasmosis in a red fox (*Vulpes vulpes*): a case report. Sound/Visual production (digital), National Veterinary Institute.

General rights

Copyright and moral rights for the publications made accessible in the public portal are retained by the authors and/or other copyright owners and it is a condition of accessing publications that users recognise and abide by the legal requirements associated with these rights.

- Users may download and print one copy of any publication from the public portal for the purpose of private study or research.
- You may not further distribute the material or use it for any profit-making activity or commercial gain
- You may freely distribute the URL identifying the publication in the public portal

If you believe that this document breaches copyright please contact us providing details, and we will remove access to the work immediately and investigate your claim.

Slide seminar

Main topic seminar: Parasitic diseases

Toxoplasmosis in a red fox (*Vulpes vulpes*), a case report

The 38th Annual Meeting and Symposium,

Nordic Society of Veterinary Pathology.

The Fram Centre, Tromsø, Norway

June 11th – 13th 2014

Tim K. Jensen

E-mail: tije@vet.dtu.dk

SLIDE SEMINAR SUBMISSION FORM, NSVP 2014

Slide for

<input checked="" type="checkbox"/>	main topic seminar: parasitic and/or vector-borne diseases
<input type="checkbox"/>	mystery slide seminar

Name of
speaker:

Tim K. Jensen

Country:

Denmark

Case

582-1

No.:

Species/breed:

Fox (*Vulpes vulpes*)

Sex:

♂

Age:

Adult

History:

The fox was found dead in Jutland in an area with distemper outbreaks.

Macroscopical findings:

Adult male fox, fine body condition but emaciated, weight 4.9 kg. Dry oculo-nasal mucopurulent exudates.

The lungs were congested with signs of diffuse interstitial pneumonia. No lesions were found in the other organs.

The lung only was sampled for histopathology.

Lung: Pneumonia, diffuse interstitial to severe fibrinonecrotizing and IF positive for distempervirus. In addition numerous intracellular protozoal cysts are found.

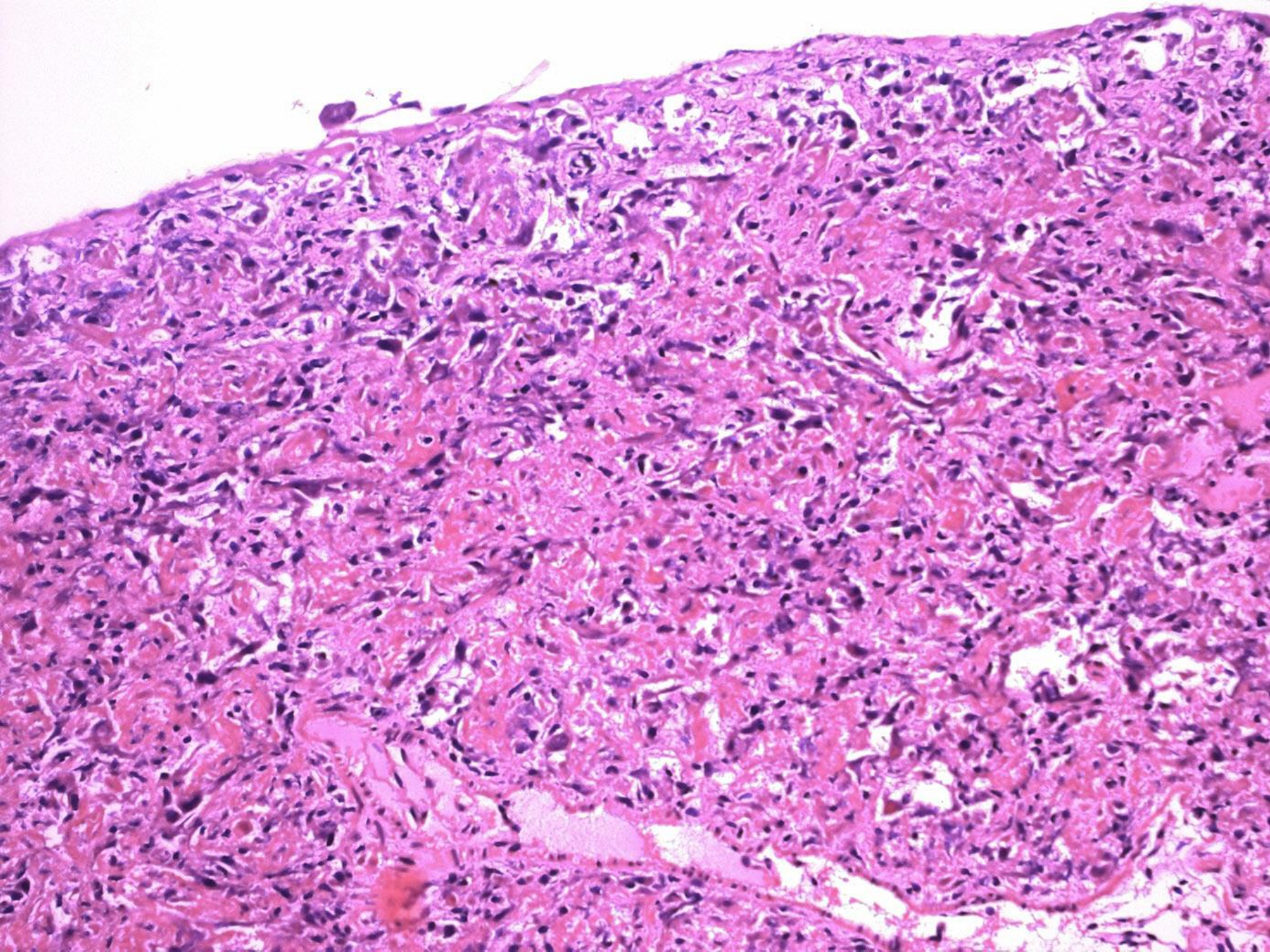

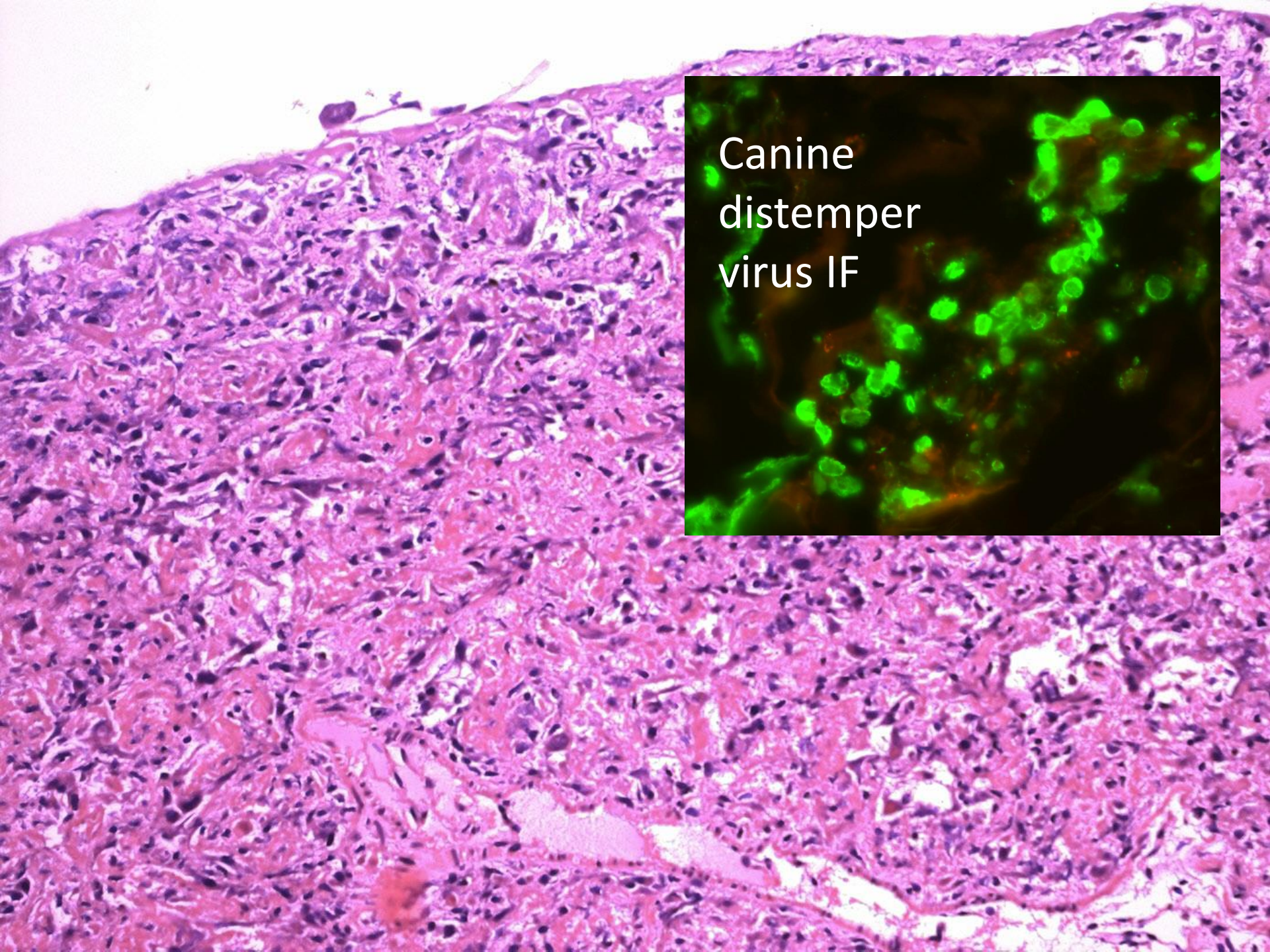

Canine
distemper
virus IF

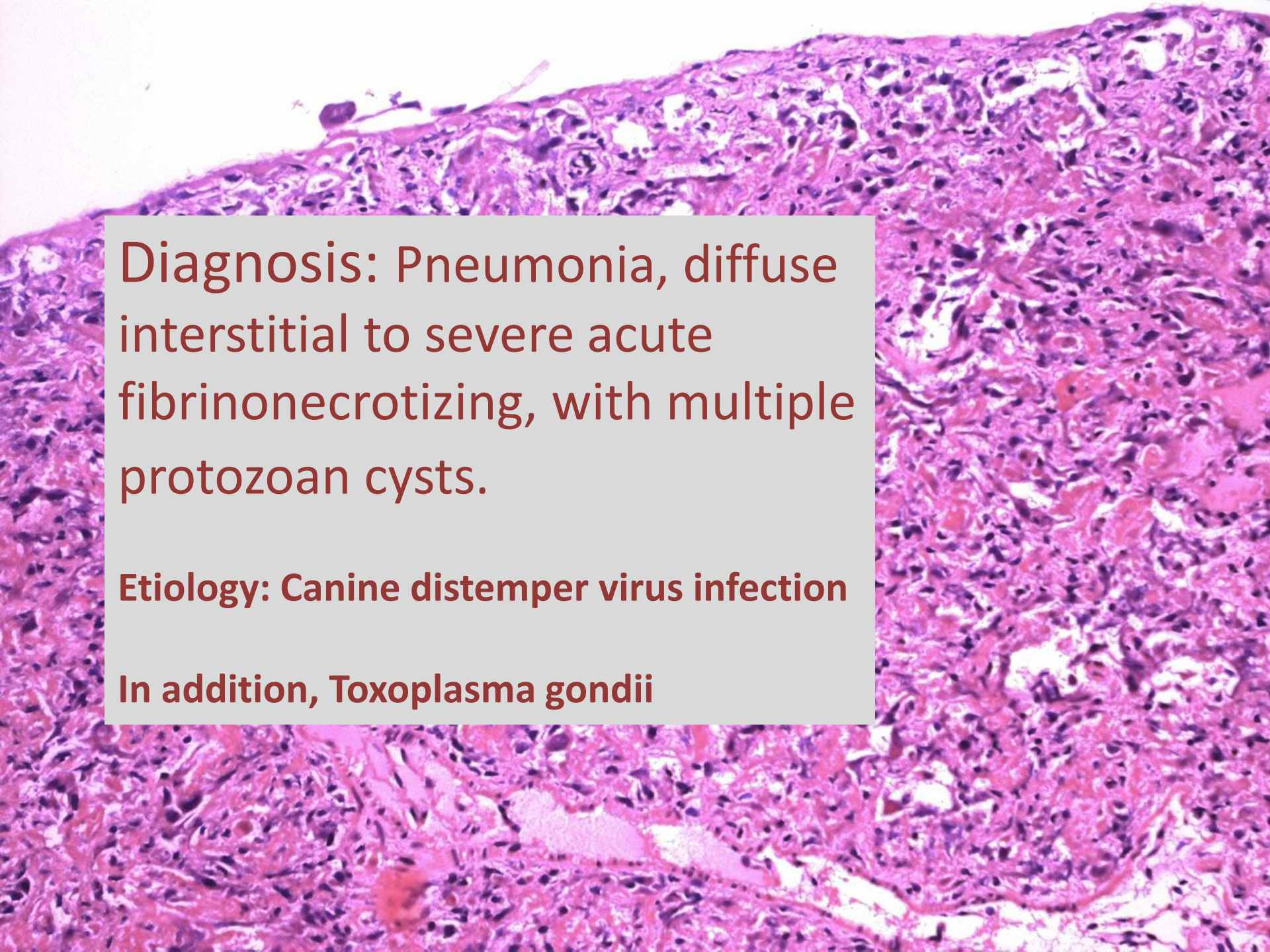






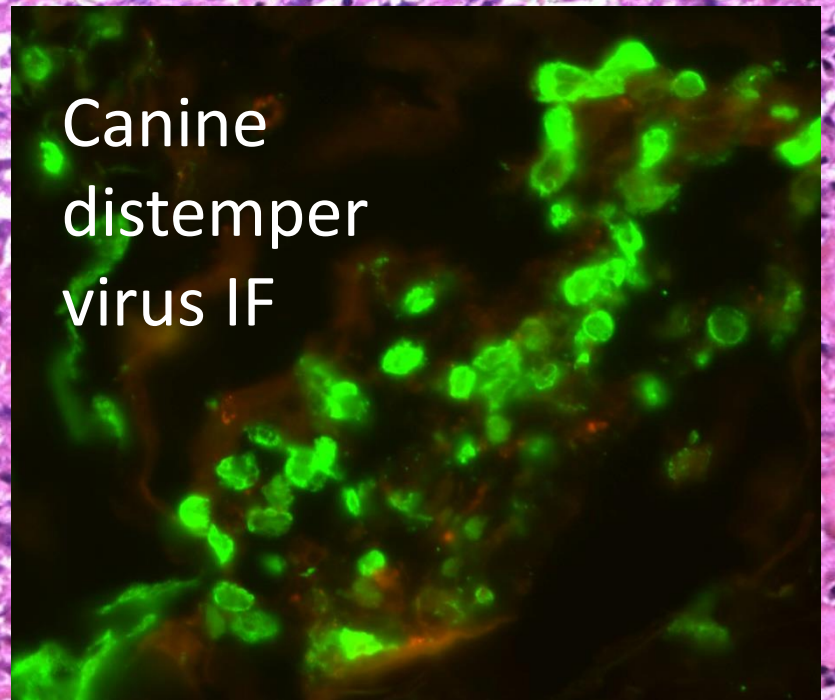

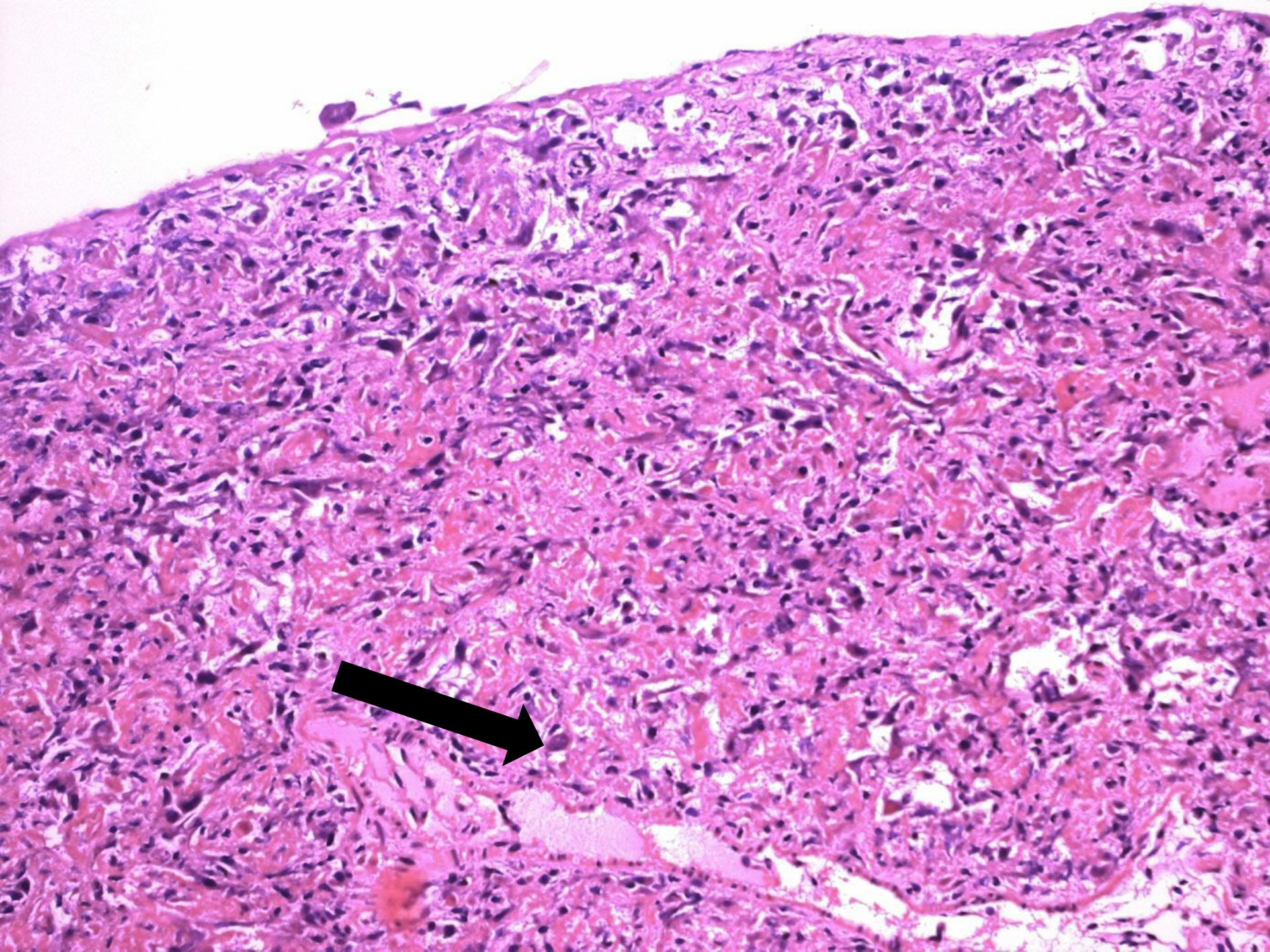

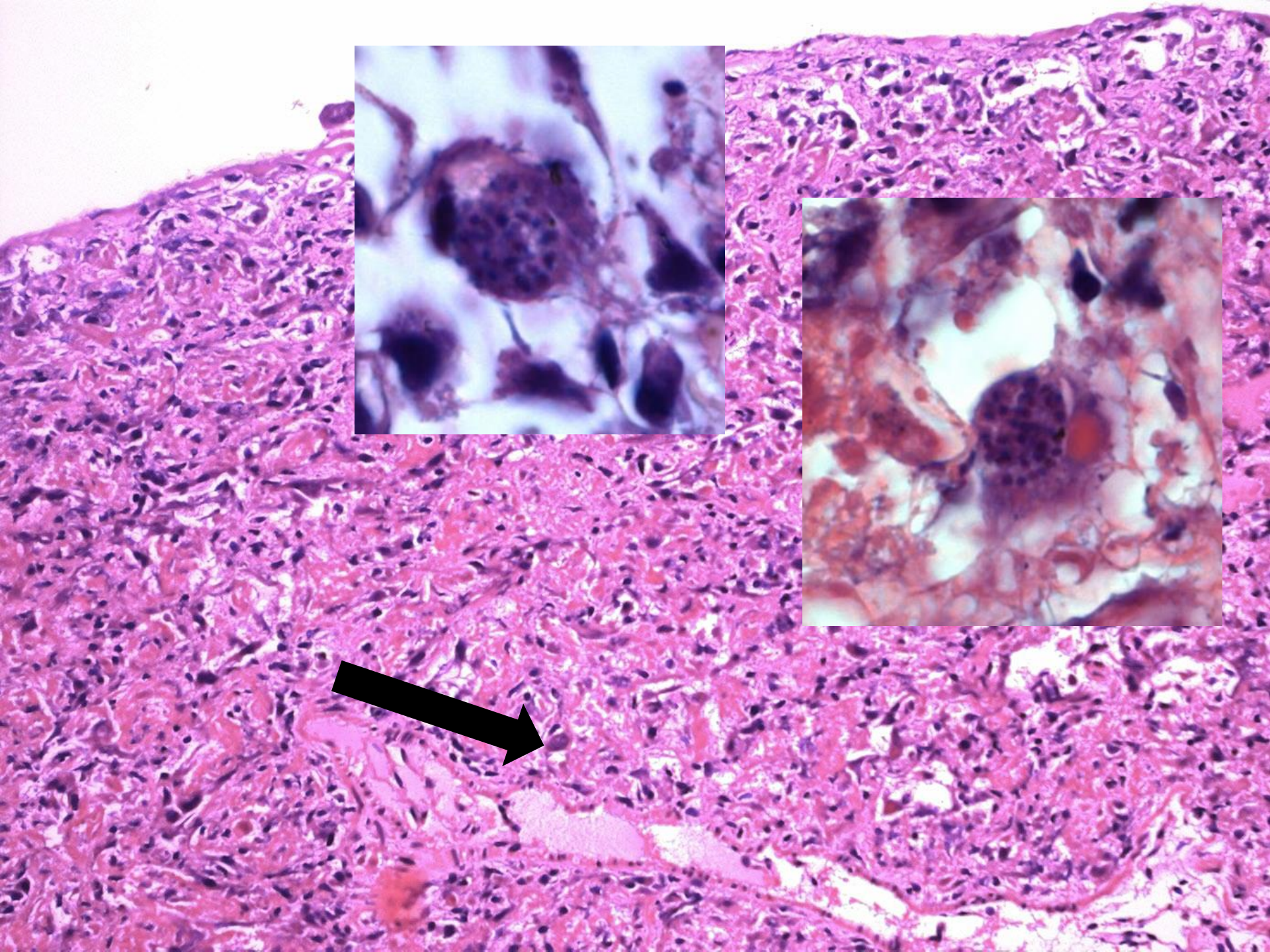

Toxoplasma gondii IHC





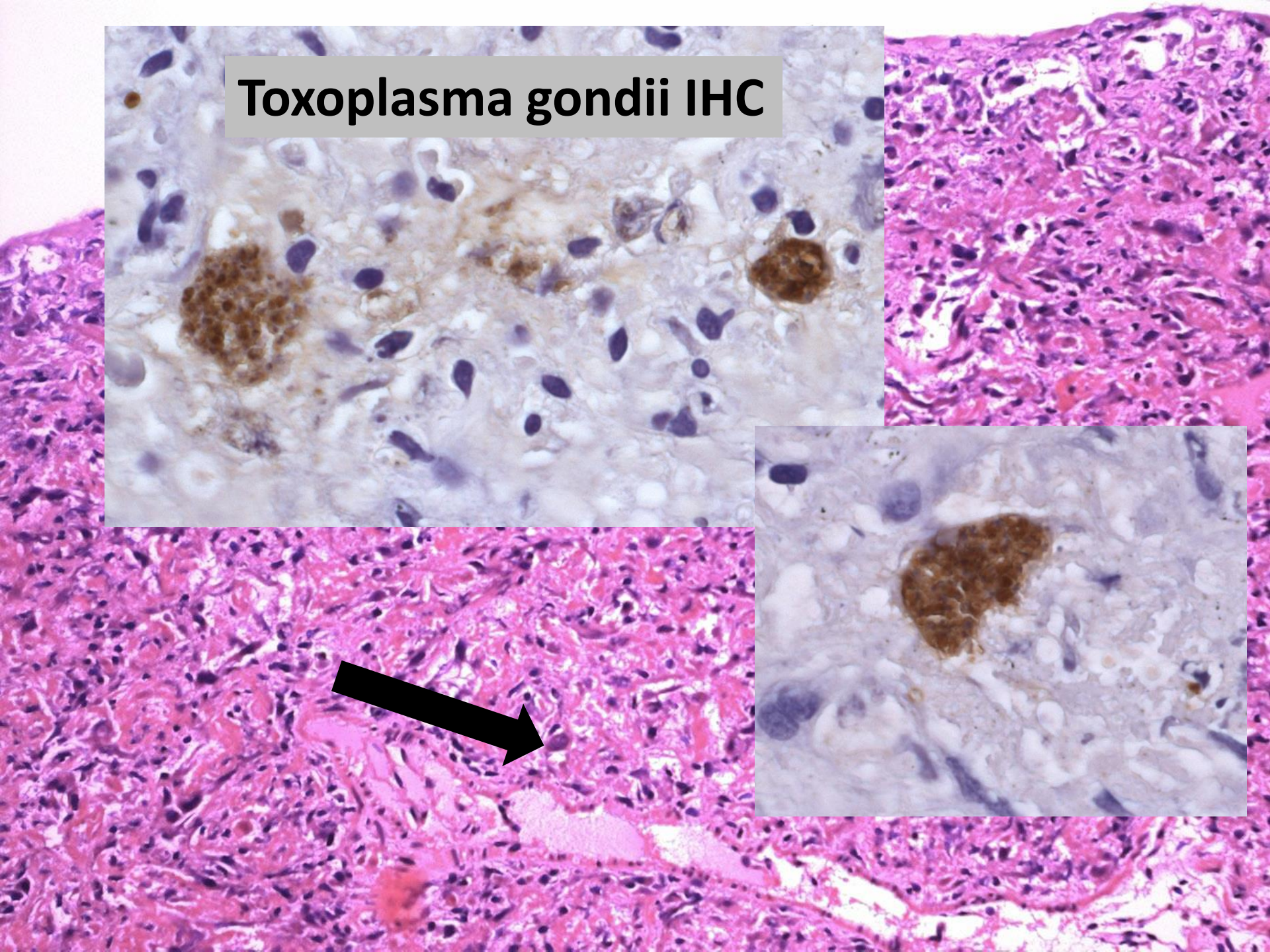

Diagnosis: Pneumonia, diffuse interstitial to severe acute fibrinonecrotizing, with multiple protozoan cysts.

Etiology: Canine distemper virus infection

In addition, *Toxoplasma gondii*

Diagnosis:

Lab1: Pneumonia, fibronectrotizing, multifocal to coalescing, severe, acute, protozoan cysts (distemper, toxoplasma)

Lab2: Pneumonia, bronchointerstitial and interstitial, necrotizing, multifocal-coalescing, severe, with syncytial cells, intracytoplasmic inclusion bodies, and protozoal organisms (distemper, toxoplasma).

Lab3: Severe, diffuse subacute bronchoinsterstial pneumonia, syncytial cells, intracytoplasmic inclusion bodies, and parasitic tissue cysts (distemper, toxoplasma).

Lab4: Pneumonia, interstitial, necrotizing, acute, protozoan organisms (toxoplasma, neospora or leishmania? distemper).

Lab5: Severe diffuse subacute necrotizing interstitial pneumonia, intracellular protozoan cysts (toxoplasma, distemper).